Rare Offshoot of a Common Malady Anaemia and Tuberculosis

GAUTHAM KOLLA¹, VISHAK ACHARYA², PRASHANTHA BALANTHIMOGRU³, ARUN MANI⁴, SHEHZAD RUMAN⁵

ABSTRACT

Haematological manifestations are one of the rarer presentations of tuberculosis and are usually of normocytic normochromic type. An association of Autoimmune Haemolytic Anaemia (AIHA) with active pulmonary tuberculosis is an exceeding rare entity, though anaemia and tuberculosis commonly co-exist. We report a patient with sputum negative pulmonary tuberculosis with associated Coomb's positive AIHA. The patient responded well to Anti- Tubercular Therapy (ATT) and low dose steroids tapered over a month.

Keywords: Acid fast bacilli, Anti tubercular therapy, Autoimmune haemolytic anaemia

CASE REPORT

A 32-year-old Indian female presented with complaints of cough with mucoid expectoration with occasional streaks of blood since 1 month accompanied by on and off fever since 15 days. She complained of easy fatigability, decreased appetite and weight loss of 2 kilograms. There was no past history of tuberculosis or contact with tuberculosis patients. She had no associated co-morbidities.

On examination, she was afebrile, had a pulse rate of 82/min, blood pressure of 130/80 mm Hg and respiratory rate 18cycles/ min. She was pale with no icterus, cyanosis, clubbing, lymphadenopathy and pedal oedema. Breath sounds were decreased over left mammary area with crepitations. Spleen was enlarged 2cm below left costal margin. Chest radiograph showed left lower zone in-homogenous opacity with air bronchogram suggestive of consolidation [Table/ Fig-1].

Initial laboratory parameters revealed Haemoglobin of 9.3g/ dl, with a total WBC count of 10,200 /mm³ (neutrophils of 64%, lymphocytes of 32 %), raised Erythrocyte Sedimentation Rate (ESR) of 83 mm/hour, peripheral blood smear revealed spherocytes, RBC agglutinates, and overall picture was suggestive of Auto immune Haemolytic Anaemia (AIHA).

Sputum sample was negative for Acid Fast Bacilli (AFB) and no organism were isolated on culture. Ultrasonography of the abdomen revealed mild splenomegaly (13cm). Direct Coomb's test was positive. Indirect Coomb's test was negative. Lactate dehydrogenase (752) and reticulocyte count (10) was elevated. Serum iron and unbound iron capacity were within normal limits. Total iron binding capacity was slightly decreased.

C-reactive protein was positive (23.69 mg/litre). C3 levels, serum uric acid, liver and renal functions were normal. Urine and stool routine were normal. No G-6PD deficiency was detected. Serologic tests for Anti-nuclear Antibody (ANA), Mycoplasma, Human immunodeficiency virus, Hepatitis B and C virus, Cytomegalovirus, Ebstein Barr virus were negative. Blood culture was also negative.

Bronchoscopy was done and lavage was sent for analysis. Bronchial lavage for AFB stain was negative. However, *Mycobacterium tuberculosis* was detected on Gene Xpert with no resistance to Rifampicin. Subsequent AFB culture was positive, and pyogenic culture revealed no growth. Patient was started on anti-tubercular therapy.

Haematologist opinion was sought in view of AIHA and high reticulocyte count - Use of low dose steroids was advised along with anti-tubercular therapy. However, pulsed steroid therapy was avoided in view of underlying active tuberculosis.

She was discharged with tapering dose of steroids over a month. Haematological parameters improved after one and a half month of anti-tubercular therapy. Haemoglobin improved from 8.4 mg/dl to 13.4 mg/dl, ESR reduced to 6mm/hour, Coomb's test became negative and left lower zone opacity on Chest radiograph cleared [Table/Fig-2].

Case Report

DISCUSSION

AlHA represents a spectrum of disorders in which antibodies against self antigens on erthyrocyte membrane causes a shortened RBC life span. AlHA can occur as idiopathic (primary) disorder or can coexist with another disease (secondary) [1]. The incidence of AlHA is estimated to be approximately 0.8 in one lac population per year, the prevalence being 17 in one lac population per year [2].

Tuberculosis presents with a wide variety of haematological manifestations. The prevalence of anaemia among tuberculosis patients ranges between 30%-94% [3]. Anaemia in tuberculosis often gets corrected with treatment of tuberculosis and mostly does not require specific interventions, the most common being normocytic normochromic anaemia of chronic disease. In a study done by Bashir et al., 34% of tuberculosis patients had anaemia of chronic disease, 24% had iron deficiency anaemia, 16% had severe iron deficiency anaemia, 5% had macrocytic anaemia, 18% had normocytic normochromic anaemia [3].

Presence of haemolytic anaemia is extremely rare in tuberculosis though cases have been reported with anti tubercular drugs like rifampicin, isoniazid, Para Amino Salicylic Acid (PAS). Many mechanisms of anaemia in tuberculosis were proposed and exact aetiology is not known. There might be suppression of erythropoiesis by inflammatory response mediators like cytokines, inhibitory effects of tumour necrosis factor alpha (TNF- α) which is released during inflammation. Other causes are nutritional deficiency, malabsorption syndrome, failure of iron utilization, bone marrow suppression [1].

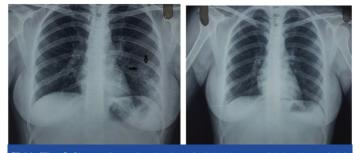

[Table/Fig-1]: Chest radiograph at the time of admission, consolidation is seen in left lower zone as depicted by an arrow. [Table/Fig-2]: Chest radiograph during follow up, resolution of consolidation.

There is no known exact aetiopathogenesis of tuberculosis patients manifesting with haemolytic anaemia, however, previous studies suggested that haemolytic anaemia and other manifestations like pancytopenia, myelofibrosis could develop with the injection of tubercle bacilli or their products [4]. In our study and other previous studies, response of AIHA to ATT suggests the possible aetiological role of tuberculosis in pathogenesis of AIHA. AIHA is exceedingly rare in tuberculosis. As per our knowledge, till date only few cases of AIHA associated with tuberculosis have been reported. Amongst these, majorities were extra pulmonary or disseminated tuberculosis [4].

Previous studies concluded that tuberculosis with AIHA improved with ATT alone [5], some improved with combination of ATT and steroids, some even required blood transfusions as well in addition to anti-tubercular therapy [2], some patients had miliary tuberculosis with AIHA who responded to anti-tubercular therapy alone [6] and childhood tuberculosis with AIHA responded to both ATT and steroids combination [7].

Such an association of AIHA with tuberculosis may have therapeutic implication. In the presence of active tuberculosis, use of high dose steroids (like in pulse therapy) can be detrimental to the patient. The cases mentioned in [Table/Fig-3] where pulmonary tuberculosis was the site, had either sputum/bronchial lavage smear tested positive for acid fast bacilli or tuberculosis was confirmed by imaging. Our study had both sputum and bronchial lavage smear negative for acid fast bacilli; gene Xpert was positive for tuberculosis. ATT was started before culture for AFB report came and Coomb's test was negative within a month of starting ATT. The rarity of our case is the unusual presentation of AIHA in patient with smear negative but culture positive and Gene Xpert positive pulmonary tuberculosis, which has not been reported so far to the best of our knowledge.

Main Author/ Year/Place	Sex/Age	Site	Treatment
Gupta [8] /2005 (India)	Male/8	Abdominal	ATT, Glucocorticoids
Khemiri [9] /2008 (Tunisia)	Female /11	Pulmonary	ATT
Nandennavar [1]/2011(India)	Female /19	Lymph-nodal	ATT
Wu [10] /2012	Female /24	Disseminated Tuberculosis with Mycoplasma pneumonia	ATT/Packed red blood cell transfusion
Kumar [11] /2013(India)	Male/23	Endobronchial (biopsy from lesion positive for AFB)	ATT
Safe [12] /2013 (Brazil)	Female/18	Disseminated	ATT/Packed red blood cell transfusion
Somalwar [13] /2013 (India)	Male/22	Disseminated	ATT/Packed red blood cell transfusion/Glucocorticoids
Bahbahani [4] /2014 (Kuwait)	Female/24	Disseminated	ATT/Glucocorticoids/Packed red blood cell transfusion
Anurag/Richa [2] 2015 (India)	Female /25	Pulmonary	ATT/ Packed red blood transfusion
[Table/Fig-3]: Case reports of tuberculosis and AIHA in India and elsewhere in last decade.			

CONCLUSION

Although rare, AIHA should be considered in the differential diagnosis of anaemia in tuberculosis patients. Also, our study highlights the need of a detailed evaluation for detecting pulmonary tuberculosis when there is strong clinical suspicion even though sputum was negative. The patient responded to ATT along with low dose steroid tapered over a month implying the effectiveness of ATT for treatment of AIHA in tuberculosis patients. AIHA with active tuberculosis often gets corrected with treatment and resolution of tuberculosis as in our case possibly implicating a more complex association that needs more studies to unearth this cause affect association.

ACKNOWLEDGEMENTS

1. Dr. Vishak Acharya, Dr. Arun. M, Dr. Prashantha Balanthimogru; all the above are my professors who consistently assisted me in this case report preparation with their insights and expertise.

2. Dr. Shehzad Ruman - Colleague helped in patient history and records collection.

3. I would like to thank Dr. Archith Boloor for encouraging and supporting me during my tough times.

REFERENCES

- Nandennavar M, Cyriac S, Krishnakumar TG. Immune haemolytic anaemia in a patient with tuberculous lymphadenitis. *Journal of Global Infectious Diseases*. 2011;3(1):89.
- [2] Anurag L, Richa C. Cold agglutinin induced haemolytic anaemia in a patient with pulmonary tuberculosis. *Int J Med Res Health Sci.* 2015;4(4):911-12.
- [3] Bashir BA, Abdallah SA, Mohamedani AA. Anaemia among patients with pulmonary tuberculosis in port sudan, eastern sudan. *International Journal of Recent Scientific Research*. 2015;6:4128-31.
- [4] Bahbahani H, Al-Rashed M, Almahmeed M. Tuberculosis and autoimmune haemolytic anaemia: Case report and literature review. *Journal of Applied Haematology*. 2014;5(4):164.
- [5] Turgut M, Uzun O, Kelkitli E, Özer O. Pulmonary tuberculosis associated with autoimmune haemolytic anaemia: an unusual presentation. *Turk J Haematol.* 2002;19(4):477-80.
- [6] Kuo PH, Yang PC, Kuo SS, Luh KT. Severe immune haemolytic anaemia in disseminated tuberculosis with response to antituberculosis therapy. CHEST Journal. 2001;119(6):1961-63.
- [7] Bakhshi S, Rao IS, Jain V, Arya LS. Autoimmune haemolytic anaemia complicating disseminated childhood tuberculosis. *The Indian Journal of Pediatrics*. 2004;71(6):549-51.
- [8] Gupta V, Bhatia BD. Abdominal tuberculosis with autoimmune haemolytic anaemia. *The Indian Journal of Pediatrics*. 2005;72(2):175-76.
- [9] Khemiri M, Zouari S, Barsaoui S. Autoimmune bicytopenia in pulmonary tuberculosis. Report of a pediatric case. *Respiratory Medicine CME*. 2008;1(4):281-83.
- [10] Wu B, Rong R. Cold agglutinin syndrome with severe haemolytic anaemia in a patient diagnosed of disseminated tuberculosis and concomitant Mycoplasma pneumoniae infection. *Transfusion Medicine*. 2012;22(2):151-52.
- [11] Kumar S, Kambar VM, Bheemaraya D, Chaitra CS. Autoimmune haemolytic anaemia in a patient with endobronchial tuberculosis. *JEMDS*. 2013;17(2):2944-45.
- [12] Safe IP, O'brien C, Ferreira FR, Souza ML, Ramasawmy R. Tuberculosis associated with transient haemolytic anaemia responsive to tuberculosis chaemotherapy: a case report. *Brazilian Journal of Infectious Diseases*. 2013;17(1):110-11.
- [13] Somalwar A, Aher A, Zanwar V, Kolpakwar K. Tubercular lymphadenitis and abdominal tuberculosis with autoimmune haemolytic anaemia and severe intravascular haemolysis. *Annals of Tropical Medicine and Public Health*. 2013;6(1):123.

PARTICULARS OF CONTRIBUTORS:

- 1. Junior Resident, Department of Internal Medicine, Kasturba Medical College (KMC), Mangalore, Karnataka, India.
- 2. Professor and Head, Department of Pulmonary Medicine, Kasturba Medical College, Mangalore, Karnataka, India.
- 3. Senior Resident, Department of Medicine, Consultant; Department of Hematology, Kasturba Medical College, Mangalore, Karnataka, India.
- 4. Senior Resident, Department of Pulmonary Medicine, Kasturba Medical College, Mangalore, Karnataka, India.
- 5. Junior Resident, Department of Internal Medicine, Kasturba Medical College, Mangalore, Karnataka, India.

NAME, ADDRESS, E-MAIL ID OF THE CORRESPONDING AUTHOR: Dr. Gautham Kolla,

S/O K. Ashok Kumar, Plot no-84/A, G-1, Road no-11, Nagavilla Apartments, Filmnagar, Jubilee Hills, Hyderabad, Telangana -500096, India. E-mail: kollagautham@gmail.com

Date of Submission: Apr 16, 2016 Date of Peer Review: May 23, 2016 Date of Acceptance: Jun 15, 2016 Date of Publishing: Aug 01, 2016

FINANCIAL OR OTHER COMPETING INTERESTS: None.